



J . GIRON – P . FAJADET

F, 68 ans

Suivi « digestif » ....

BILAN ANATOMIQUE ...Anecdotique ....



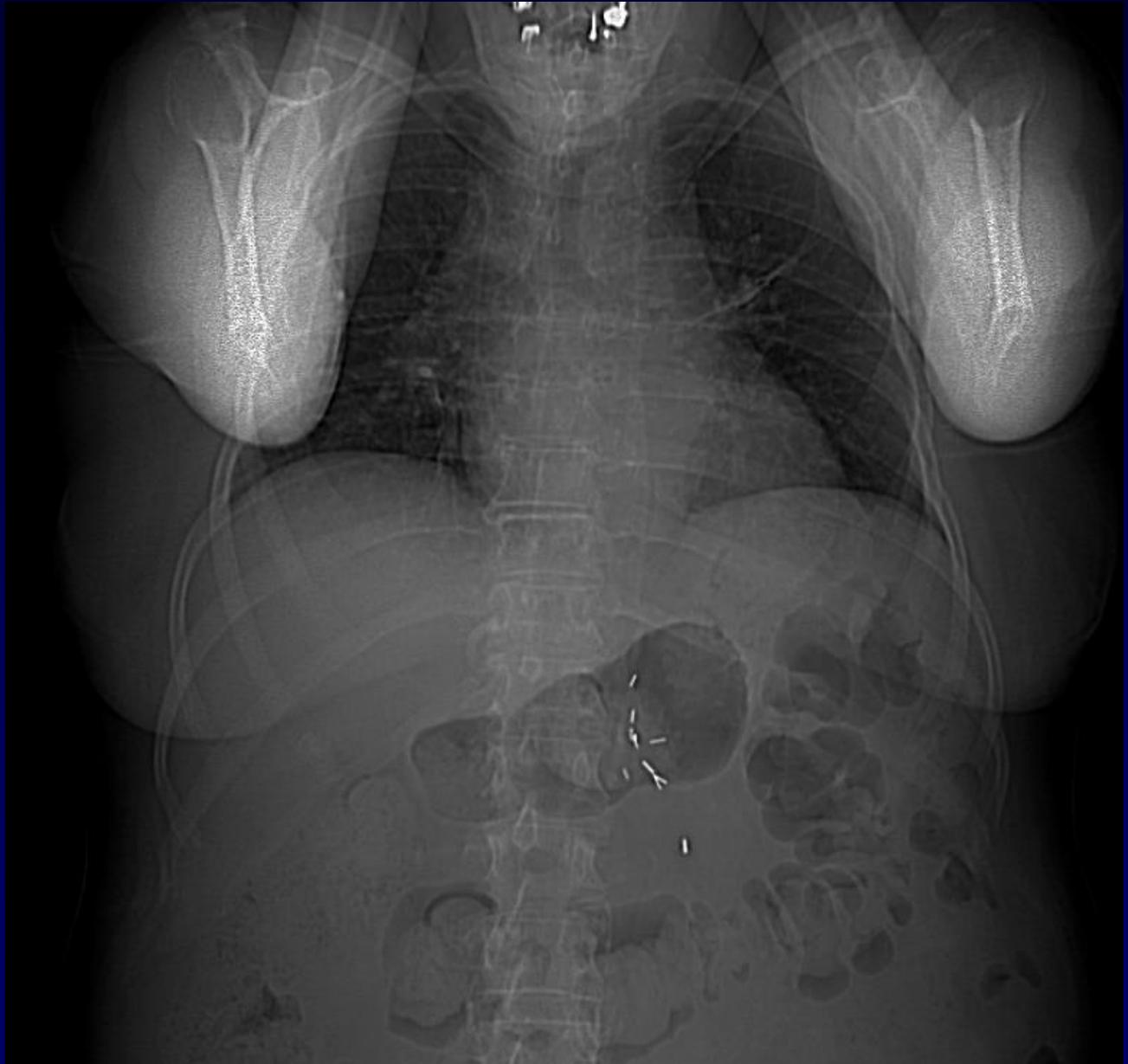

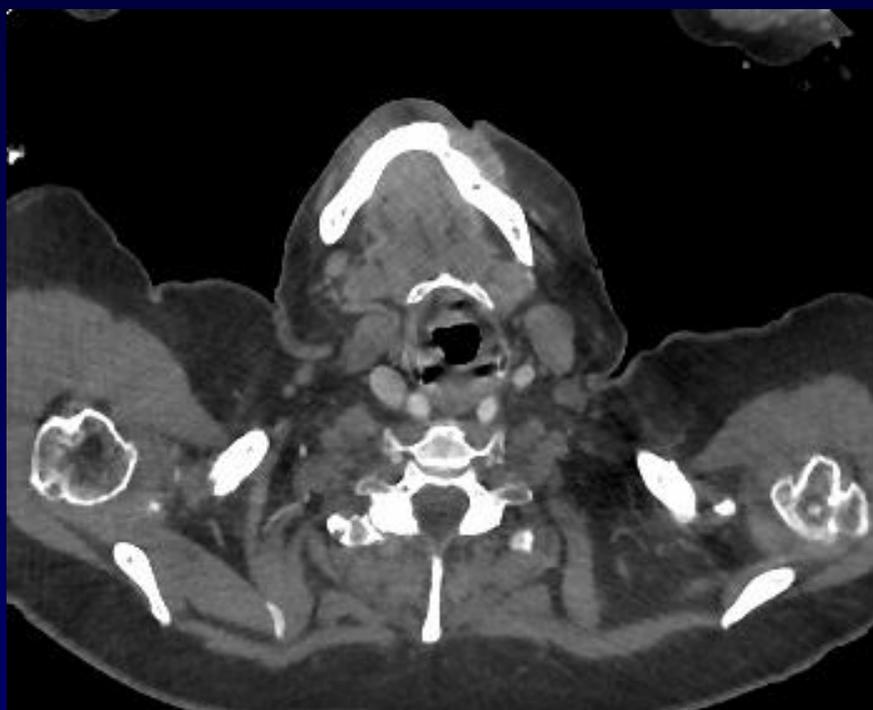

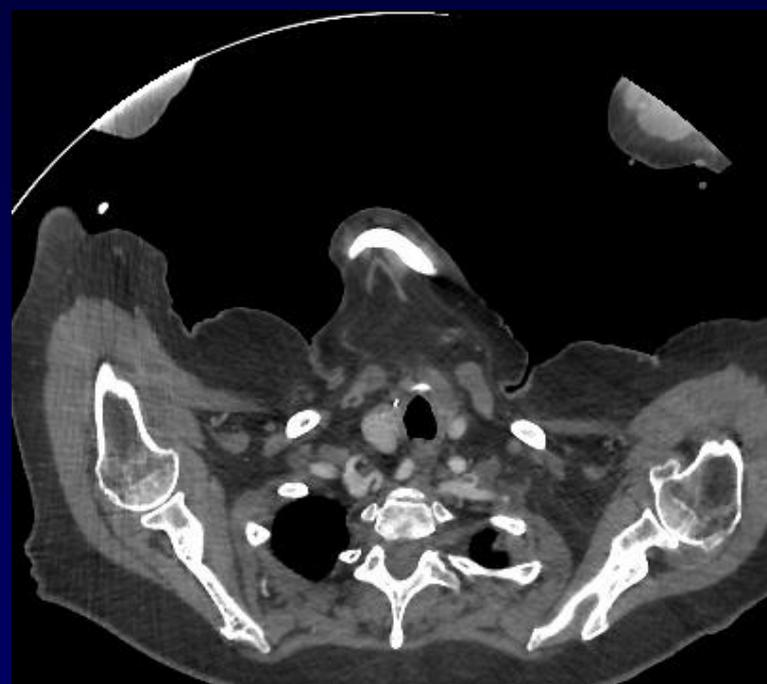

**2 carotides habituelles ??**





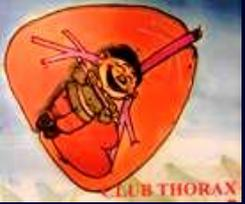

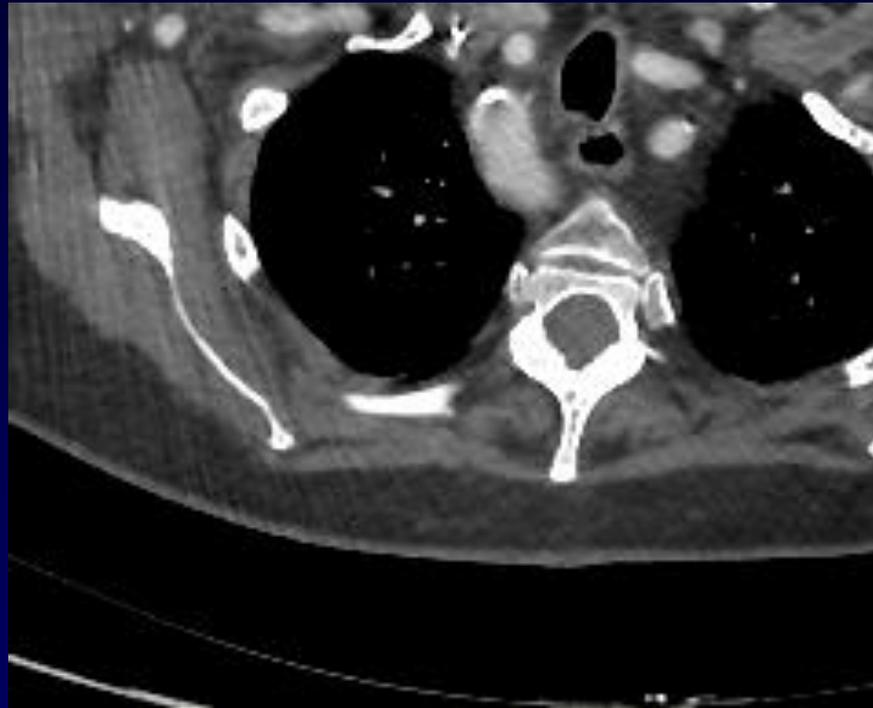

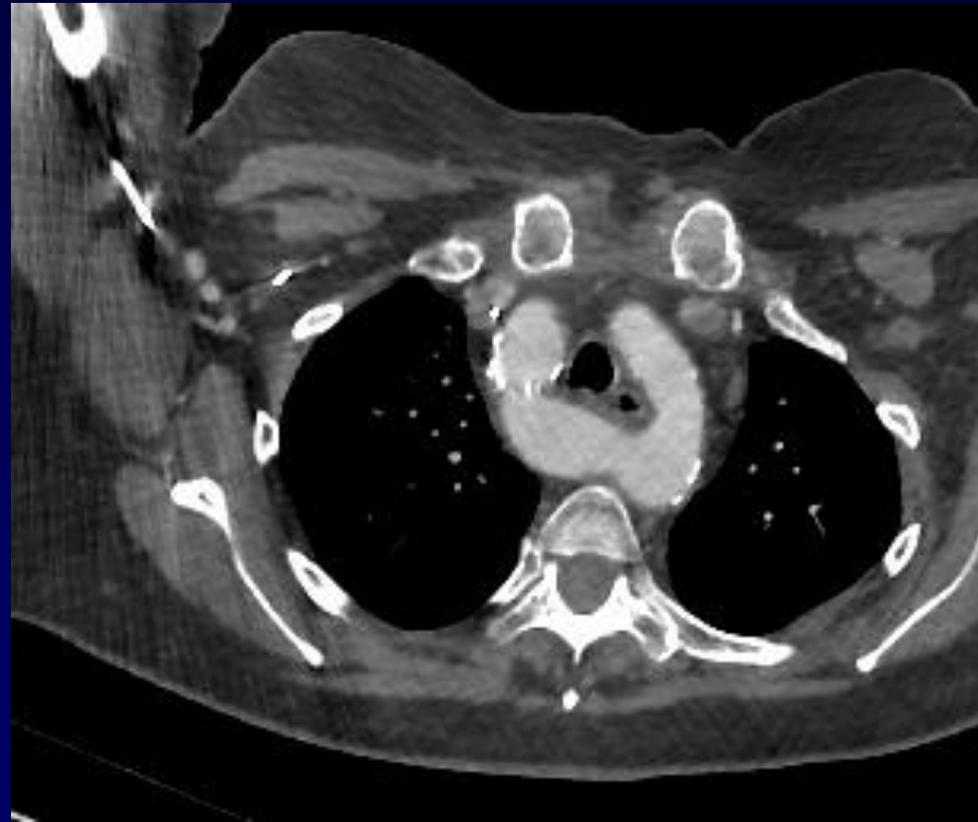

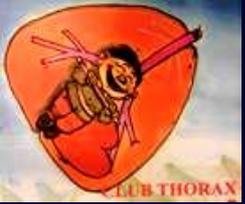

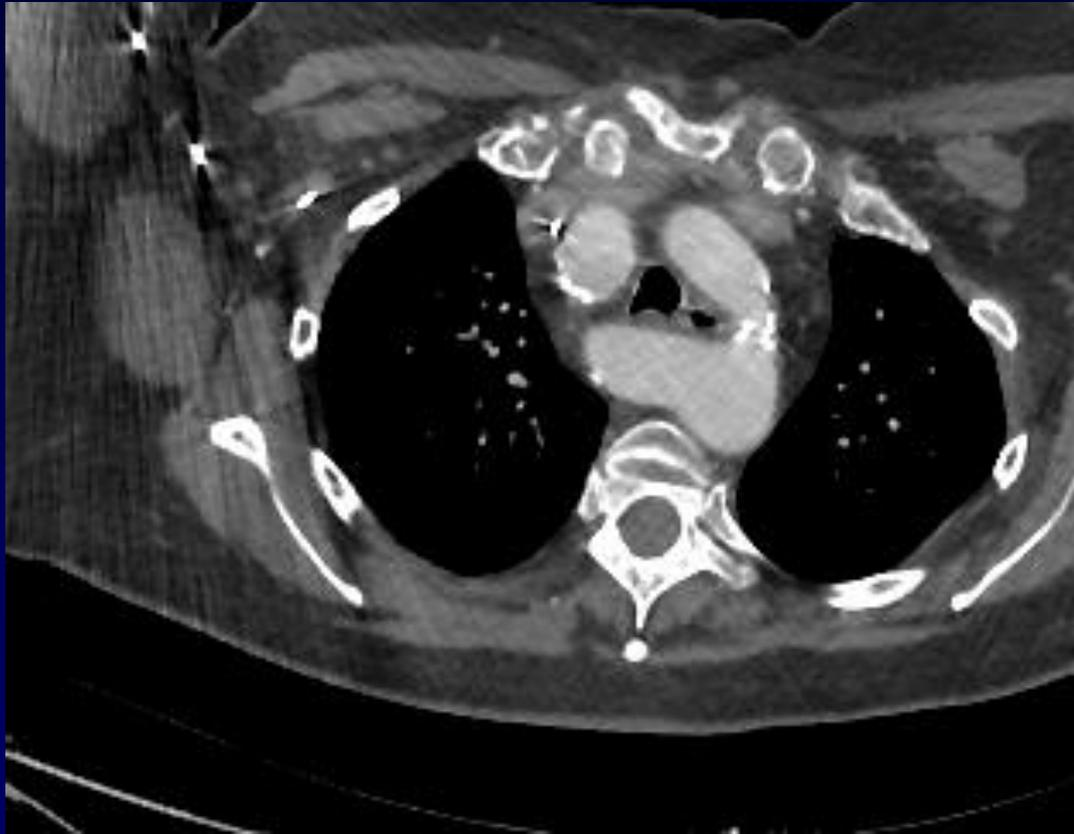

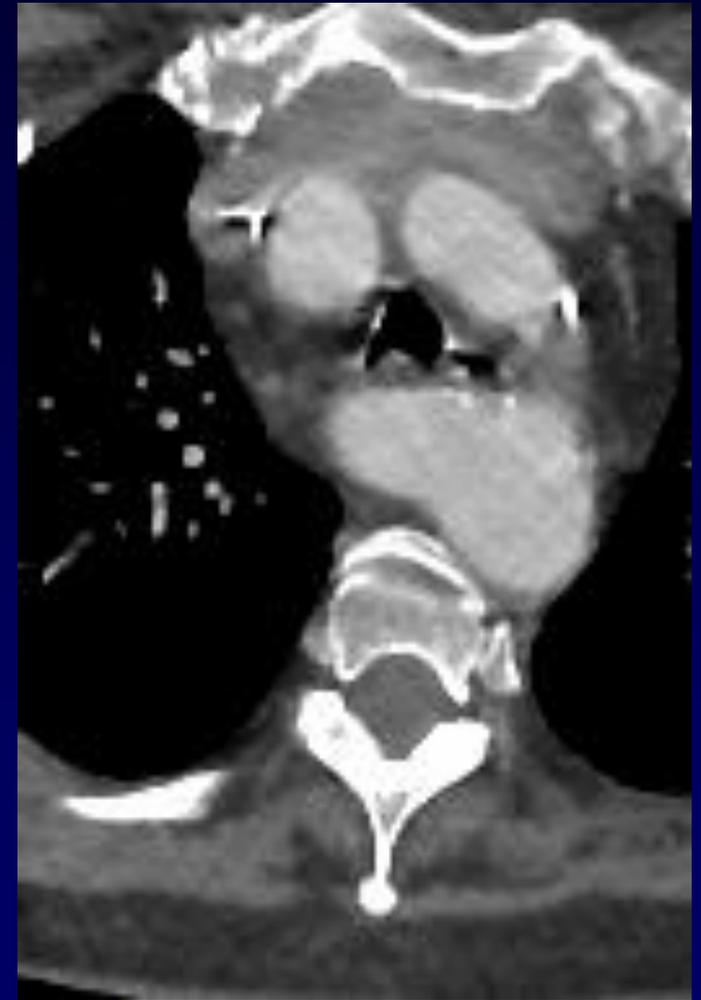

**DOUBLE ARC** *circulant*





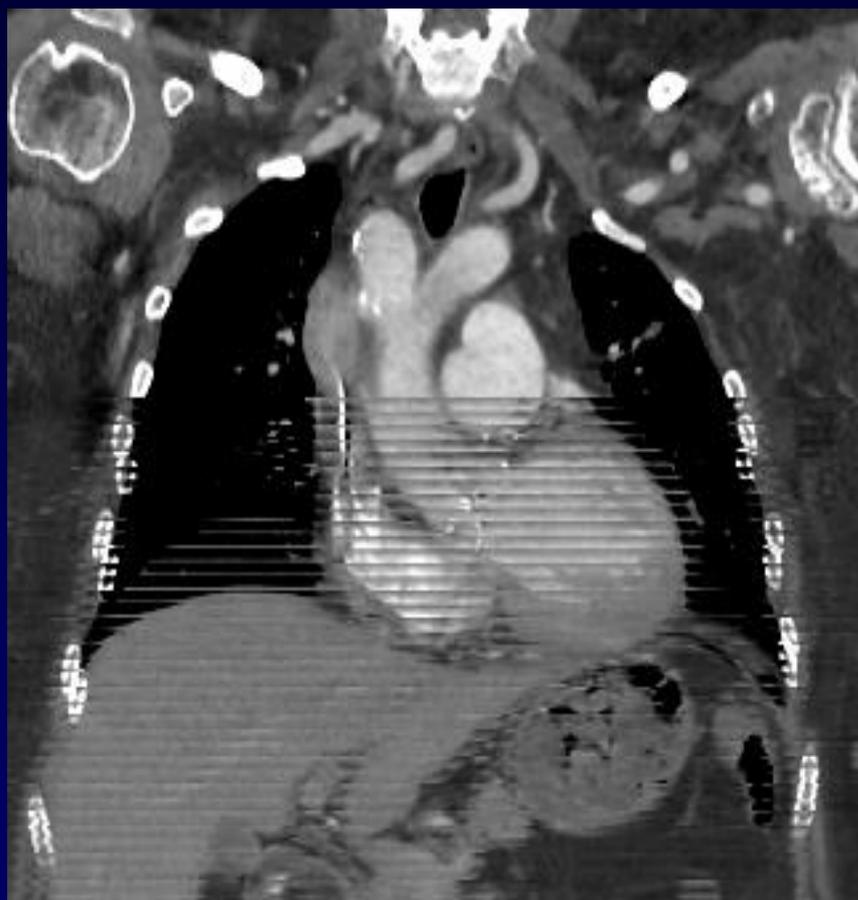

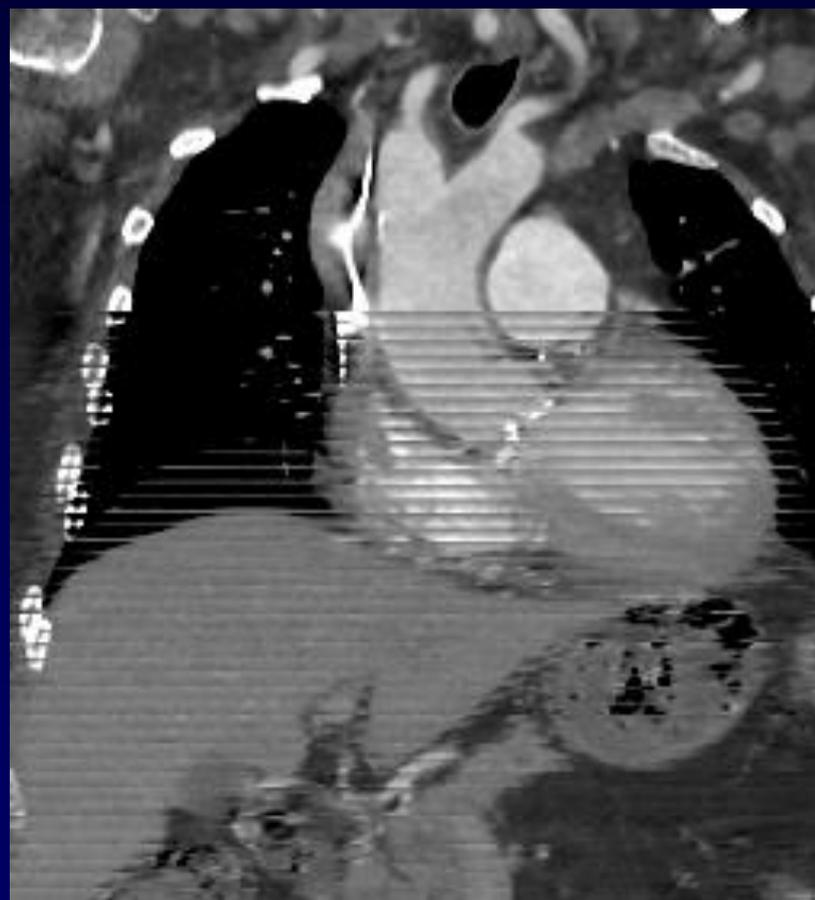

**Diagnostic ?**



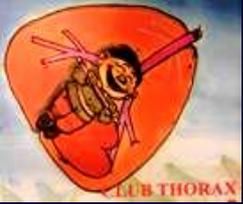

## **Diagnostic**

**Double arc circulant  
asymptomatique  
depuis ...68 ans !!**

**Chaque carotide naît de son arc (lyre)**